



Case Report

Open myomectomy as an approach to removal of multiple large uterine fibroids

Anshu Baser¹, Akriti Gupta^{1,*}, D M Dabholkar¹, Sushil Kumar¹

¹Dept. of Obstetrics and Gynecology, Mahatma Gandhi Mission Institute of Health Sciences, Navi Mumbai, Maharashtra, India



ARTICLE INFO

Article history:

Received 05-08-2020

Accepted 21-09-2020

Available online 07-12-2020

Keywords:

Large myomas

Heavy menstrual bleeding

Primary infertility

Degenerative changes

ABSTRACT

Uterine fibroids are the commonest tumors in women of child bearing age.¹ These often lead to significant morbidity especially in young women. The most common symptoms associated with leiomyomas are heavy menstrual bleeding, chronic pelvic pain, infertility pressure symptoms, and repeated abortions.² Fibroids can cause infertility by distorting the uterine cavity thereby preventing fertilization or implantation of the fertilized ovum. We here present a case series of three patients presenting with multiple uterine fibroids with varied symptomatology who underwent open myomectomy.

© This is an open access article distributed under the terms of the Creative Commons Attribution License (<https://creativecommons.org/licenses/by/4.0/>) which permits unrestricted use, distribution, and reproduction in any medium, provided the original author and source are credited.

1. Case 1

A 32yr old female, nulligravida married since 4 years, eager to conceive presented to us with complaints of heavy menstrual bleeding and a large abdominal mass. Patient had a history of multiple blood transfusions previously due to anemia occurring as a result of heavy menstrual bleeding.

On examination her uterus was around 28 weeks size hard firm. Ultrasound of the abdomen was done which was suggestive of multiple fibroids with degenerative changes the largest being 10*9cm.

Patient was admitted for an open Myomectomy after reserving adequate blood and need for SOS hysterectomy. Intraoperatively the uterus was enlarged with multiple uterine fibroid of varying size and with degenerative changes. 15 fibroids were removed weighing a total of 1.345kg. Patient required multiple blood transfusions however was discharged on post-operative day 5.

2. Case 2

A 35-year old nulligravida married for 2 years eager to conceive presented to us with complaints of pain in

abdomen on and off since 2-3 years.

On examination per abdomen her uterus was around 24 weeks size, firm, mobile.

Ultrasound of abdomen and pelvis was done s/o- bulky uterus with multiple fibroids, largest in fundal region measuring 13.92*11.94 cm.

Patient was taken for an open Myomectomy. A large fund fibroid of around 12cm and 2 small fibroids from the posterolateral wall were removed weighing a total of 845gms.

Patient was discharged on POD5.

Patient followed up at regular intervals 1 month, 3 months, 6 months and 1 year.

3. Case 3

A 32-year-old female X, Parity1 abortion 1 previous LSCS presented to us with complaints of pain in abdomen on and off since 3 years. On examination the uterus was 20-22weeks. On ultrasound, uterus size was 12.2 x 7.8 x 10.4 cm anteverted, bulky uterus. Multiple heteroechoic predominant hypoechoic with evidence of minimal vascularity suggestive of anterior wall fibroid 4.6 x 5.3 cm in upper segment and 3.9 x 3.9 cm in lower segment, posterior wall fibroid 3.7 x 4.5 cm, pedunculated fibroid 9.9

* Corresponding author.

E-mail address: rythm313@gmail.com (A. Gupta).



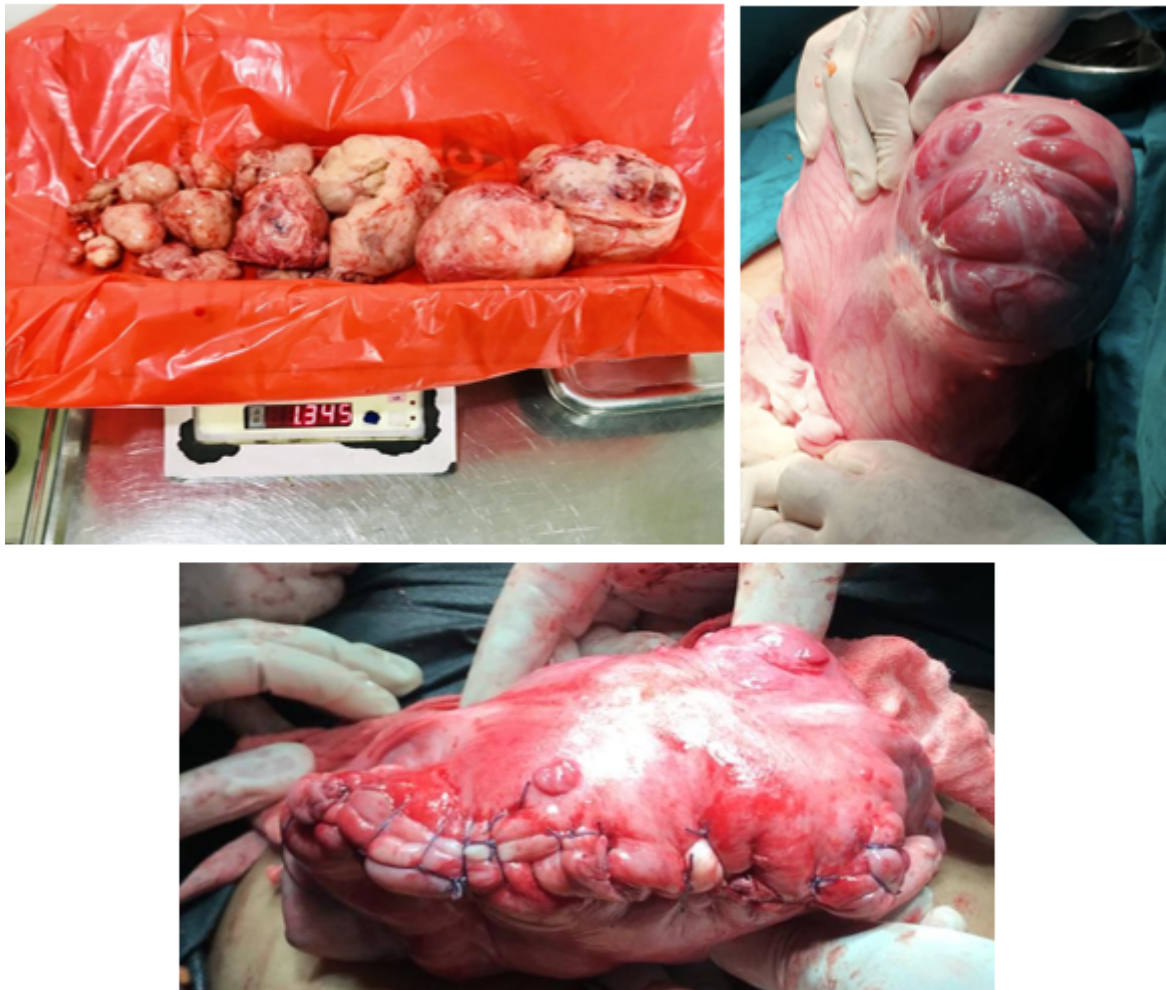

Fig. 1: Case 1

x 6.8 cm arising from uterus extending to left adnexa. On CT scan revealed a large fibroid 19 x 11 x 10 cm fibroid.

Open myomectomy done, largest fibroid removed from anterior wall 16 x 8 cm.

4. Material and Methods

Preoperative preparation: All patients were kept Nil by mouth for 12 hrs and adequate bowel preparation was given. Adequate blood and blood products were reserved preoperatively. Average duration of operative procedure was 1 and $\frac{1}{2}$ to 2 hrs.

4.1. Operative procedure

Intraoperatively Foley's catheter was kept in uterine cavity and infiltrated with 30cc normal saline + methylene blue. This would help to diagnose if uterine cavity was accidentally opened.

Abdomen was opened in layers, uterus was exteriorized and infiltration was done with diluted vasopressin. Myoma

was hooked with myoma screw and single uterine incision was made. Myoma was separated from the capsule, base clamped and hemostatic sutures taken.

4.2. Uterine cavity was not opened

Intraoperative blood loss was managed by blood and blood product transfusion.

Postoperative anemia was corrected by blood transfusion.

Patients were discharged on post-operative day 5. Patients were followed up at intervals of 1 month and 3 months, 6 months and 1 year.

Patients were assessed on the basis of post operative pain, menstrual regularity, fertility and any abnormal uterine bleeding.

5. Results

On follow up assessment all three patients achieved regular menstrual cycles after 3 months interval from the operation.



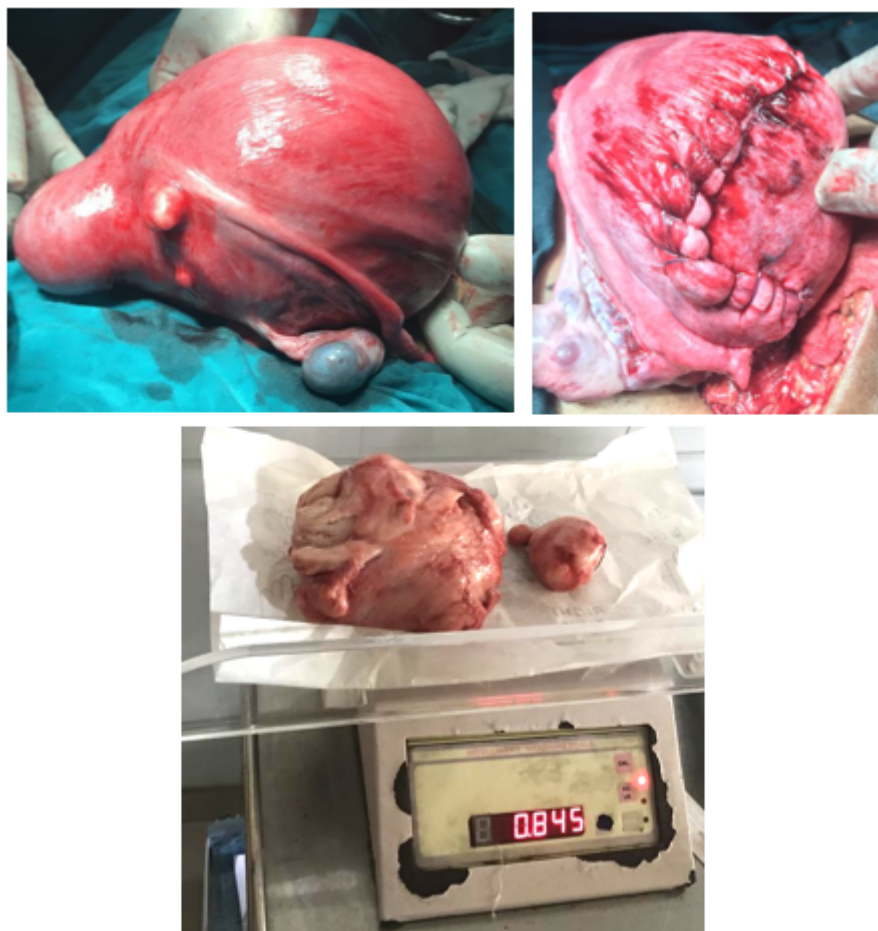

Fig. 2: Case 2

Hysteroscopic evaluation for adhesions was not done however none of the patients reported abnormal uterine bleeding. The degree of post operative pain at intervals of 1 month was 5/10 and 0/10 on subsequent follow up visits. One out of the 3 patients had a spontaneous conception 6 months post surgery.

6. Discussion

Uterine fibroids are the most common gynecological tumors occurring in women in their reproductive years. Fibroids can lead to various complications. These are symptomatic in around 50% women. Myomectomy is defined as surgical removal of uterine fibroid or myoma. There are various modalities available for management of fibroids including conservative oral and parenteral treatment, conservative and radical surgery, and newer techniques such as uterine artery embolization and radiofrequency ablation.³

Given their size and location, it is unsurprising that simple physical impedance to the transport of sperm, egg or embryo has been proffered as a mechanism to explain the anti-fertility effects of fibroids. Location rather than size of

fibroid is of importance submucous myomas distorting the uterine cavity are particularly implicated in infertility.⁴

The process of describing the location, size, and character of uterine fibroids, commonly referred to as 'fibroid mapping'. Myoma mapping is an important component of planning any procedure for myoma removal. It is a definite and reproducible method to describe the entire disease. Earlier crude methods such as physical examination and hystero-salpingography were used however with modern advancement many new techniques are available. A 2 dimensional ultrasound is the most commonly available and used, a transvaginal scan is considered superior to a trans-abdominal scan. Other modalities such as Three Dimensional Ultrasonography, Infusion Sonohysterography, 3D Sonohysterography, Magnetic Resonance Imaging (MRI), Conventional Hysterosalpingography (HSG) and Computed Tomography Scan (CT scan) are also now being used.⁵

The method preferred in this particular study was Open myomectomy. The most common complication of open myomectomy is intraoperative haemorrhage requiring blood transfusion. In a study conducted by Kikelomo T Adesina



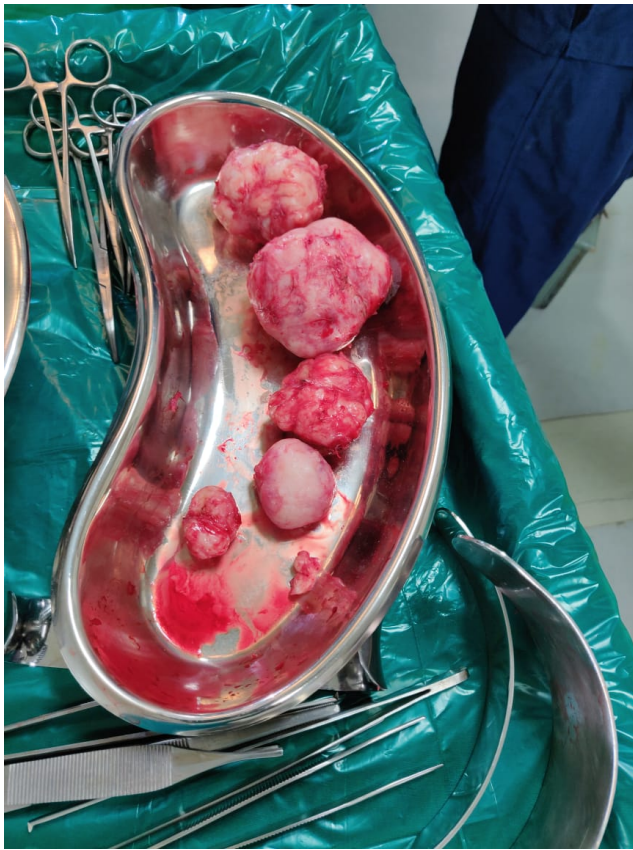

Fig. 3: Case 3

et al. the incidence was found to be 21.2%.¹ The use of vasopressin infiltration has shown to reduce the incidence of intraoperative bleeding, in a study conducted by H. Fletcher et al. there was <800ml blood loss in vasopressin group compared to 1000ml in tourniquet group.⁶

Another complication associated with open or laparoscopic myomectomy is breach of endometrial cavity after inability to determine the correct plane and in case of smaller fibroids closer to the uterine cavity.⁷ In a study conducted by Gupta et al. 2013 there was a 30% incidence of post-operative adhesions following breach of endometrial cavity.⁸

The use of an intrauterine balloon post-operatively has demonstrated to reduce the incidence of post-operative adhesions. In a pilot study conducted by Dr. Sadhana Gupta et al. it was found that in cases where there was breach of the uterine cavity during myomectomy insertion of a intrauterine balloon till 4th postoperative day reduced the incidence of postoperative adhesions. There were intrauterine adhesions in 3 out of 10 women in control group compared to no adhesions in 16 women in study group on 6month follow up hysteroscopy.⁹

Intrauterine balloon can also be place preoperatively.¹⁰ This offers the following advantages:

1. Palpation of the Foley catheter balloon through the myometrium can provide the surgeon with information about the location of the cavity.
2. The Foley catheter can be used to inject methylene blue into the uterine cavity, aiding diagnosis of cavity breach.
3. Repair of the endometrium is facilitated by the presence of the Foley balloon.
4. If a cavity breach occurs following repair of the defect, the Foley balloon can be left in the uterine cavity for 10 days to minimize the risk of intrauterine adhesion formation¹¹

Laparoscopic myomectomy is the preferred surgical management of fibroids however it has the disadvantage of longer operating time, specialized equipment and surgical expertise.

Open myomectomy offers the advantage of removal of all myomas through a single uterine incision with tunneling as opposed to laparoscopic surgery which requires multiple uterine incisions and also a shorter operating time and hence was the modality opted for in this case report.

In a meta-analysis conducted by Jin et al(2009) comparing laparoscopic and open myomectomy for patients with fibroids laparoscopic myomectomy was associated with decreased blood loss during surgery. Data showed that postoperative pain was also diminished. However, it took longer operation time than abdominal myomectomy. Other parameters such as rate of recurrence of myoma and rate of postoperative pregnancy were similar in both LM and OM groups.¹²

However, because of ease of surgery and lack of equipment open myomectomy for large uterine fibroids is still the procedure of choice in many centres worldwide.⁶

The aim of this case study was to demonstrate that open myomectomy still has a role in modern day gynaecological surgery. If performed with adequate preoperative preparation and skilled surgeon can lead to good patient outcome comparable to laparoscopic myomectomy.

7. Source of Funding

None.

8. Conflict of Interest

The authors declare that there is no conflict of interest.

References

1. Adesina KT, Owolabi BO, Raji HO, Olarinoye AO. Abdominal myomectomy: A retrospective review of determinants and outcomes of complications at the University of Ilorin Teaching Hospital, Ilorin, Nigeria. *Malawi Med J.* 2017;29(1):37. doi:10.4314/mmj.v29i1.6
2. Mettler L, Schollmeyer T, Tinelli A, Malvasi A, Alkatout I. Complications of Uterine Fibroids and Their Management, Surgical Management of Fibroids, Laparoscopy and Hysteroscopy versus

- Hysterectomy, Haemorrhage, Adhesions, and Complications. *Obstet Gynecol Int.* 2012;2012:1–8. doi:10.1155/2012/791248.
3. Fletcher H, Burrell C, Bassaw B, Thomas E. Complications of Uterine Fibroids and Their Management. *Obstet Gynecol Int.* 2012;2012:1–2. doi:10.1155/2012/932436.
 4. Purohit P, Vigneswaran K. Fibroids and Infertility. *Curr Obstet Gynecol Rep.* 2016;5(2):81–8. doi:10.1007/s13669-016-0162-2.
 5. Nusair B, Al-Gudah M, Chodankar R, Abdelazim IA, Faza MA. Uterine Fibroid Mapping. *Curr Obstet Gynecol Rep.* 2016;5(2):73–80. doi:10.1007/s13669-016-0154-2.
 6. Fletche H, Frederick J, Hardie M, Simeon D. A Randomized Comparison of Vasopressin and Tourniquet as Hemostatic Agents During Myomectomy. *Obstet Gynecol.* 1996;87(6):1014–8. doi:10.1016/0029-7844(96)00071-3.
 7. Rajah K, Dizdar M, Balachandren N, Kriedt K, Saridogan E, Mavrelos D. Who is at risk of endometrial cavity breach at laparoscopic myomectomy? *Facts Views Vis Obgyn.* 2019;11(3):229–33.
 8. Gupta S, Talaulikar VS, Onwude J, Manyonda I. A pilot study of Foley's catheter balloon for prevention of intrauterine adhesions following breach of uterine cavity in complex myoma surgery. *Arch Gynecol Obstet.* 2013;288(4):829–32. doi:10.1007/s00404-013-2838-4.
 9. Gupta S, Talaulikar VS, Onwude J, Manyonda I. A pilot study of Foley's catheter balloon for prevention of intrauterine adhesions following breach of uterine cavity in complex myoma surgery. *Arch Gynecol Obstet.* 2013;288(4):829–32. doi:10.1007/s00404-013-2838-4.
 10. Hatasaka HH. Acquired uterine factors and infertility. In: Carrell DT, Peterson CM, editors. *Reproductive Endocrinology and Infertility.* New York: Springer; 2010. p. 235–63.
 11. Afnan M, Coomarasamy A. Myomectomy: Breach of the Endometrial Cavity. In: *Gynecologic and Obstetric Surgery.* John Wiley & Sons, Ltd; 2016. p. 280–1. doi:10.1002/9781118298565.ch93.
 12. Jin C. Laparoscopic versus Open Myomectomy-A Meta-Analysis of Randomized Controlled Trials. *Eur J Obstet Gynecol Reprod Biol.* 2009;145:14–21.

Author biography

Anshu Baser, Junior Resident

Akriti Gupta, Junior Resident

D M Dabholkar, Assistant Professor

Sushil Kumar, HOD

Cite this article: Baser A, Gupta A, Dabholkar DM, Kumar S. Open myomectomy as an approach to removal of multiple large uterine fibroids. *Indian J Obstet Gynecol Res* 2020;7(4):614-618.