

Content available at: <https://www.ipinnovative.com/open-access-journals>

Indian Journal of Obstetrics and Gynecology Research

Journal homepage: www.ijogr.org

Case Report

A rare case of uterine leiomyosarcoma: A case report

Bhuvana Preethi^{1,*}, Usha Rajesh¹, Mala Vijaykrishnan¹

¹Dept. of Obstetrics and Gynecology, Vijaya Hospital, Chennai, Tamil Nadu, India



ARTICLE INFO

Article history:

Received 23-02-2021

Accepted 19-04-2021

Available online 25-08-2021

Keywords:

Uterine leiomyosarcoma

Tumor

ABSTRACT

Uterine leiomyosarcoma is a rare malignant tumor that arises from smooth muscle cells. It comprises of 1% of all uterine malignancy. We report a case of 54 year old Postmenopausal women with 2 episodes of postmenopausal bleeding and was diagnosed with Leiomyosarcoma of uterus.

This is an Open Access (OA) journal, and articles are distributed under the terms of the [Creative Commons Attribution-NonCommercial-ShareAlike 4.0 License](https://creativecommons.org/licenses/by-nc-sa/4.0/), which allows others to remix, tweak, and build upon the work non-commercially, as long as appropriate credit is given and the new creations are licensed under the identical terms.

For reprints contact: reprint@ipinnovative.com

1. Introduction

Leiomyosarcoma is a rare malignant tumor that arises from the smooth muscle cells. These tumors are most common in the abdomen especially in the uterus but can also occur in the skin and blood vessels. The incidence of Uterine Leiomyosarcoma is in the range of 0.5-0.7 per 100000 per women,¹ followed by endometrial stromal sarcomas with an annual incidence of 1-2 million per women.¹ These tumors are most commonly seen in women above 40 years of age with median age of 60 years. The clinical features are similar to that of leiomyoma and include abnormal vaginal bleeding (56%), palpable pelvic mass (54%) and pelvic pain (22%). Less frequently they can present with hemoperitoneum due to tumor rupture or other symptoms from extrauterine metastases.² We present a case of Postmenopausal bleeding with Uterine Leiomyosarcoma.

2. Case Report

Mrs X, 55 year old, presented to gynecology OPD with complaints of second episode of postmenopausal bleed following 9 years of menopause. The first episode of bleed was lasting for 4 days, she bleed around 60 ml on total.

She did not have any complaints of abdominal pain, loss of weight, loss of appetite, white discharge per vaginam, urinary or bowel complaints.

She was evaluated for the above complaints elsewhere and USG done showed Uterus 8.8 x 3.8 x 5.3 cm, fundal fibroid of 3,6x3 cm and ET- 20.8 mm. Both ovaries normal.

Her prior menstrual cycles were regular and she attained natural menopause 9 years ago. She has 3 children all born through Normal Vaginal delivery. She was recently diagnosed to have Subclinical Hypothyroidism and is on Tab. Eltroxin 50 mcg. No other comorbidities. No surgeries done in the past.

2.1. Clinical examination

She was moderately built. Vitals were stable. General examination was normal. Systemic examination of CVS and RS was normal. Abdominal examination showed abdomen to be soft, no mass felt, no scar was visible. Per speculum examination showed Cervix with multiparous os, transformation zone appears normal, no growth or ulcers seen on the cervix and vaginal wall appears healthy. Per vaginal examination showed Uterus 8 weeks size, retroverted and freely mobile, bilateral fornices free, no adnexal mass felt, no forniceal tenderness felt. Per rectal examination showed rectal mucosa free and Parametrium-

* Corresponding author.

E-mail address: bhuvanapreethi@gmail.com (B. Preethi).

normal.

2.2. Investigations

Routine blood and urine examination was normal. USG done showed Uterus retroverted, fibroid with increased vascularity 3.9x3.5cm seen in fundal posterior wall of the uterus impinging the cavity. ET- 21 mm, with multiple cystic spaces. Perimetrial halo seen. Bilateral ovaries normal. Pap smear done was negative for intraepithelial malignant cells.

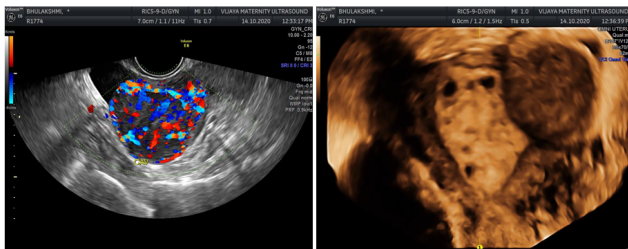

Fig. 1: Ultrasound image showing a Fibroid with increased vascularity and 3D Ultrasound showing the Fibroid on the right cornual end

2.3. Diagnostic hysteroscopy and curettage

With all the above findings she was posted for Diagnostic hysteroscopy and curettage. Intraoperative findings were A Endometrial polyp of 2x1x1 cm with stalk of 0.5 cm arising from the left lateral wall of the uterus noted and the same was removed. Right ostia couldn't be visualised due to a vascular submucous Fibroid of size 3x3 cm arising from the cornua of right side. Left ostia visualised. Rest of the uterine cavity appeared normal. A biopsy was taken from the fibroid and sent for histopathology. The histopathology report was Benign adenomatous endometrial Polyp and biopsy from the fibroid showed Smooth muscle tumor of uncertain malignant potential (STUMP). Immunohistochemistry done showed Ki 67 proliferation index– 8-10%. Desmin, SMA – Positive. Vimentin – positive.

2.4. MRI abdomen and pelvis

MRI Abdomen and Pelvis was done to look for Myometrial invasion. It was reported as A Fibroid (3.8x 3.4x 3.64 cm) in the right posterolateral wall of the uterus noted with endometrial thickening of 8.7 mm in the endometrial cavity and the margin appears smooth and regular in shape. In Precontrast T1W image – No heterogeneity, no haemorrhage on the cystic lesion was seen. T2W images – the lesion is heterogenous and high intensity areas which can be due to hemorrhage. Post Contrast T1W image – Non homogenous contrast enhancement. It appears non enhancing necrotic/ hemorrhagic areas. No

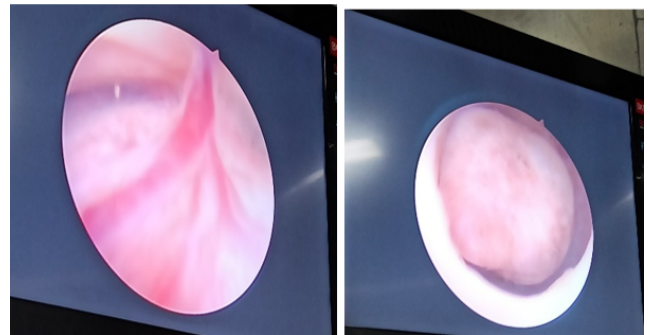

Fig. 2: Hysteroscopy image showing the Fibroid with increased vascularity and the second image showing the endometrial polyp

nodal involvement. No myometrial invasion, Parametrial invasion.

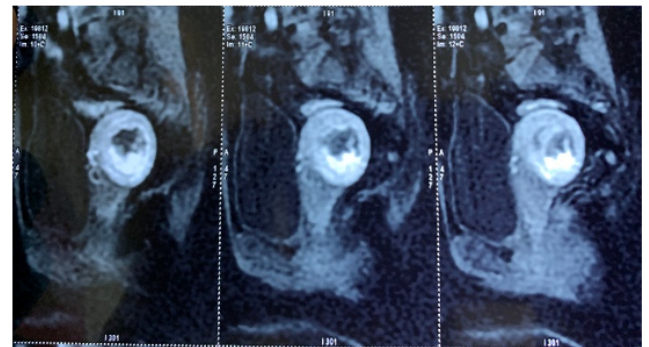

Fig. 3:

2.5. Surgery

After obtaining Oncologist opinion, she was taken up for Total Abdominal Hysterectomy with Bilateral salpingo-oophorectomy. Peritoneal washing was taken and sent for cytology. Intraoperative findings include Uterus 8 weeks of size. Bilateral tubes and ovaries normal. 4x4 cm fibroid present in the fundus towards to the right cornual side. Peritoneum and other organs appeared normal.

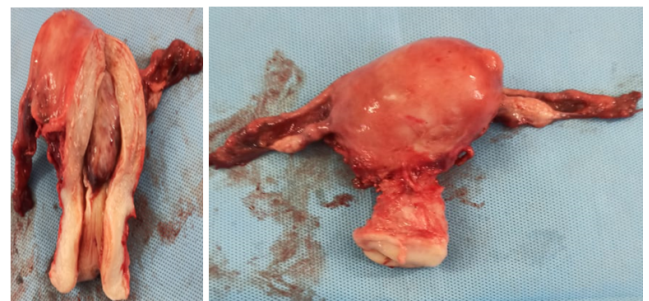

Fig. 4: Gross and cut section image of the uterus with the fibroid, bilateral fallopian tube and bilateral ovaries

2.6. Clinicohistopathology findings

Cutsection showed A Circumscribed grey white fleshy lesion with areas of necrosis measuring 3.5x3.5x3.5 cm in right fundal region. The Histopathology report was Uterine Leiomyosarcoma stage-1a (pT1aX0M0). The following findings were noted in HPE Coagulative tumor necrosis, severe atypia, No. of mitotic figures - 4-6/10 HPF. There was no LVSI. The postoperative period was uneventful. She was discharged on day 4. She was reviewed 3 months later with PET scan which was normal with no areas of increase uptake.

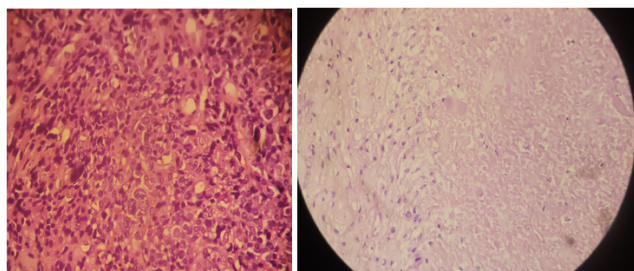

Fig. 5: Microscopic image of uterine Leiomyosarcoma in high power and low power magnification

3. Discussion

Uterine Leiomyosarcoma has an ability to mimic benign uterine fibroids, and there is no preoperative diagnostic tool that has sufficient sensibility and specificity to exclude malignancy in women with uterine fibroids. The incidence of sarcomas in patients operated for leiomyomas is 0.23%.^{2,3} Uterine leiomyosarcoma comprises ~1% of all uterine malignancies—average age of occurrence being 40–50 years.^{3,4} Metastasis from leiomyosarcoma of uterus occurs mainly to lung, liver, brain, kidney, and bones. Secondaries to ovary from uterine leiomyosarcomas are, however, very rare (3.5%).⁵ On the basis of the FIGO 2009 classification, upto 68% of Leiomyosarcomas are diagnosed as stage I and only upto 22% are diagnosed as stage IV.⁶

The MRI findings for leiomyosarcoma is a large infiltrating myometrial mass of heterogeneous hypointensity on T1-weighted images, with irregular and ill-defined margins. On T2-weighted images they show intermediate to high signal intensity, with central hyperintensity indicative of extensive necrosis. After contrast administration, they present early heterogeneous enhancement due to the aforementioned areas of necrosis and haemorrhage.^{5,7–9} Therefore, the imaging characteristics of the primary lesion, rather than secondary signs of malignancy, will ultimately help in differential diagnosis and drive treatment stratification. While relatively rare, uterine LMSs carry a poor prognosis even when confined to the uterus, as they are responsible for a

quarter of the deaths from uterine malignancies, with 5-year survival rates ranging from 46–53%. Additionally, LMSs also have a 50–70% rate of recurrence with up to 40% occurring in the lungs and up to 13% in the pelvis. Local recurrences are salvageable with surgery. Isolated pulmonary metastasis can also be resected, with overall survival of 45% and 35% at five and 10 years, respectively.^{6,10}

4. Conclusion

Uterine Leiomyosarcoma is a rare malignant tumor which arises from the smooth muscle cells of the uterus.

It comprises of 1% of all uterine malignancy. Although the possibility of leiomyoma turning into leiomyosarcoma is only 0.2%, it must always be suspected in a postmenopausal woman with submucous fibroid or postmenopausal women with fibroid showing increased vascularity. Surgery is the primary treatment for leiomyosarcoma and the 5-year survival rate for Stage I is 50% as it is an aggressive tumor with poor prognosis. Currently, there is no proven benefit of using further chemotherapy or radiotherapy after complete surgical removal. The treatment for metastatic and recurrent disease needs to be determined by case to case basis.

5. Source of Funding

None.

6. Conflict of Interest

The authors declare that there is no conflict of interest.

References

1. Harlow BL, Weiss NS, Lofton S. The epidemiology of sarcomas of the uterus. *J Natl Cancer Inst.* 1986;76:399–402.
2. D'Angelo E, Prat J. Uterine sarcomas: A review. *Gynecol Oncol.* 2010;116:131–9.
3. Parker WH, Fu YS, Berek JS. Uterine sarcoma in patients operated on for presumed leiomyoma and rapidly growing leiomyoma. *Obstet Gynecol.* 1994;83:414–8.
4. Ricci S, Stone RL, Fader AN. Uterine leiomyosarcoma: epidemiology, contemporary treatment strategies and the impact of uterine morcellation. *Gynecol Oncol.* 2017;145:208–16.
5. Tamai K, Koyama T, Saga T, Morisawa N, Fujimoto K, Mikami Y, et al. The utility of diffusion-weighted MR imaging for differentiating uterine sarcomas from benign leiomyomas. *Eur Radio.* 2008;18(4):723–30. doi:10.1007/s00330-007-0787-7.
6. Pelmus M, Penault-Llorca F, Guillou L, Bertrand CF, Trassard G, Leroux M, et al. Prognostic factors in early-stage leiomyosarcoma of the uterus. *Int J Gynecol Cancer.* 2009;19(3):385–90.
7. Shah SH, Jagannathan JP, Krajewski K, O'Regan K, George S, Ramaiya NH, et al. Uterine sarcomas: then and now. *AJR Am J Roentgenol.* 2012;199(1):213–23.
8. Rha SE, Byun JY, Jung SE, Lee SL, Cho SM, Hwang SS, et al. CT and MRI of uterine sarcomas and their mimickers. *AJR Am J Roentgenol.* 2003;181(5):1369–74.
9. Thomassin-Naggara I, Dechoux S, Bonneau C. How to differentiate benign from malignant myometrial tumours using MR imaging. *Eur Radiol.* 2013;23:2306–14.

10. Seagle BL, Sobecki-Rausch J, Strohl AE, Shilpi A, Grace A, Shahabi S. Prognosis and treatment of uterine leiomyosarcoma: A National Cancer Database study. *Gynecol Oncol.* 2017;145(1):61–70.

Usha Rajesh, Senior Resident

Mala Vijaykrishnan, HOD

Author biography

Bhuvana Preethi, Post Graduate

Cite this article: Preethi B, Rajesh U, Vijaykrishnan M. A rare case of uterine leiomyosarcoma: A case report. *Indian J Obstet Gynecol Res* 2021;8(3):404-407.