

A rare case of Jeune syndrome (Asphyxiating thoracic dystrophy)

Manish R Pandya^{1,*}, Kalpana Khandheriya², G S Patel³, Ravi Vachhani⁴, Zeel Gajera⁵

¹Professor & HOD, ²Associate Professor, ³Assistant Professor, ^{4,5}Junior Resident, Scientific Research Institute, Surendranagar, Gujarat

***Corresponding Author:**

Email: drmanish.pandya@gmail.com

Abstract

A rare case of Jeune syndrome (Asphyxiating thoracic dystrophy) found in ultrasound examination of fetus describing short thorax, short all long bones with polydactyly.

Keywords: Jeune Syndrome, USG, Asphyxiating thoracic dystrophy

Access this article online	
Quick Response Code:	Website: www.innovativepublication.com
	DOI: 10.5958/2394-2754.2016.00063.1

Right foot: 40.2mm
Left Humerus: 23.0mm
Right Humerus: 22.3mm
Left Femur: 27.6mm
Right Femur: 27.0mm
Left Radius: 23.0mm
Right Radius: 21.2mm
Left Ulna: 20.3mm
Right Ulna: 20.1mm
Left Tibia: 20.1mm
Right Tibia: 22.6mm
Left Fibula: 21.3mm
Right Fibula: 23.3mm
Left Femur/foot: 0.69
Right Femur/foot: 0.67

Introduction

Jeune syndrome also known as Asphyxiating Thoracic Dystrophy is a rare genetic congenital disorder that affects a fetus's cartilage and bone development. It affects the pelvis, ribcage, arms and legs.¹

Case Report

A 27 years old Hindu primi female with BMI 17 had 23 weeks of pregnancy and came to Mahavir Hospital (Scientific Research Institute) for the first time. Routine check-up was done.

On ultrasound examination²

Biometry:

BPD: 57.4mm

HC: 205.6mm

AC: 169.4mm

FL: 25.4 mm

HUMERUS: 23.1 mm

Efw: 350gm

Presentation: cephalic

Fetal heart activity visualized and fetal movement was normal

Placental site: anterior grade 0

Nuchal and Skin: Nuchal oedema

Thorax: chest wall was long and narrow (BELL SHAPED)

Heart: Normal 4 chambers, 3 vessels outflow tract GIT and Urinary tract normal

Extremities

Left foot: 39.9mm

Hands

1. overlapping fingers left side
2. right side polydactyly

Feet

1. Humerus: fractured and short bilateral³
2. Femur: bowed and short bilateral
3. Tibia: short bilateral
4. Fibula: short bilateral
5. Ulna: short bilateral
6. Radius: short bilateral

Discussion

Jeune syndrome was first described by M Jeune in 1955^{1,2,14}: Jeune syndrome is an autosomal recessive disorder³ that affects the bone development in fetus. It affects about 1 in every 100,000 to 130,000.

If mother and father both carry this gene, every child they conceive has a one-in-four chance of having this syndrome.

Jeune syndrome cause abnormality in child's thoracic cage,⁵ pelvis, both upper limbs and lower limbs thoracic cage are smaller and narrower than usual and keep fetus lungs under develop so fetus is not able to breath properly ex utero and can have URTI or LRTI or respiratory failure.

Usually children born with jeune syndrome are not able to pass infancy but those have early childhood have to suffer from renal and cardiac problems which are severe in nature³

In utero fetus have both limbs are underdeveloped and small in size and fragile and get easy fracture in side uterus also

Fetus have renal abnormality like renal failure form cystic renal disease.

Liver failure because of hepatic cirrhosis and retinal problem.^{3,4,5}

X- Ray features^{6,7}:

1. Short and narrow elongated thoracic cage (Bell shaped)
2. Handle bar (High Riding) clavicle
3. Costochondral junction are irregular
4. Short and broad phallanges
5. Short distal upper and lower limbs
6. Polydactyly
7. Epiphysis are coned shaped
8. Acetabulam may be trident or dyspalstic with flat roof
9. Iliac bones –short and flared
10. Femoral epiphysis may have premature closure

USG finding

1. cirrhosis of liver⁸
2. renal disease (cystic kidney)⁹
3. cystic disease of pancreas

Genetic Make Up

Different 11 genes are found to have mutation for Asphyxiating Thoracic dystrophy most common change in gene IFT80, DYNC2CHI has also found in 50% of cases.¹⁰

The genes are involving in making of protein that found on tip of cilia and are involved in a process called IFT- intra flageller transport.

Sonic Hedgehog pathways is essential for growth and proliferation and maturation of cells to live cartilage and bone and this is deficient in Jeune syndrome.

Abnormality of cilia in tissue of kidney, liver, retina can cause symptoms in respective organs.

Asphyxiating thoracic dystrophy is one part of group disorders like skeletal ciliopathy or ciliary chondrodysplasias.^{11,13}

SRPSs(short rib-polydactyly Syndrome) are also seen in jenuue syndrome.

This is an inherited autosomal resseive pattern means both copies of the gene in each cell have mutations

Treatment

Prognosis is very poor and variable ad there is marked phenotypic variation.

Ex utero those survivors have lung complication because of thoracic cage abnormalities and may go for mortality.



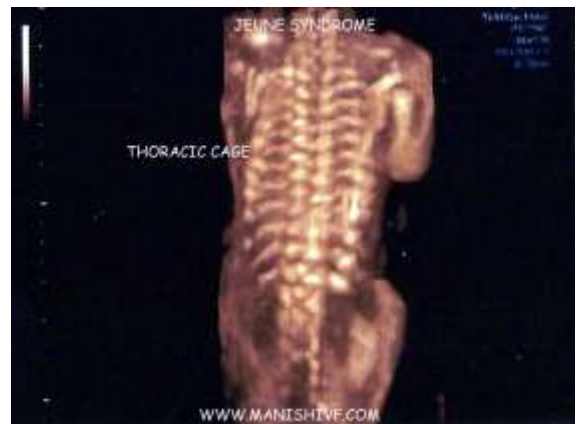

Fig. 1 a: Thoracic cage 3D



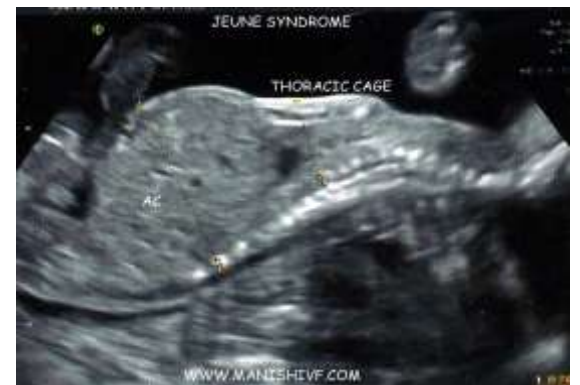

Fig. 2 b: Thoracic cage 2D



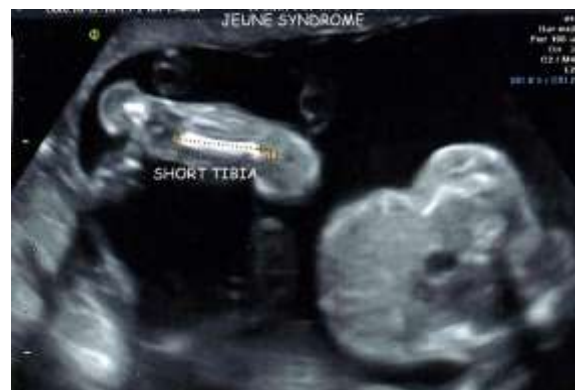

Fig. 2: Short tibia



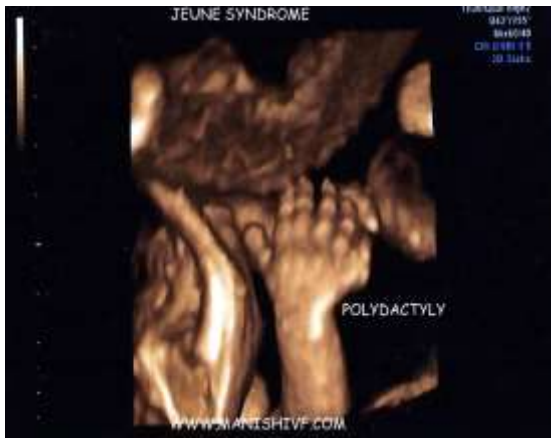

Fig. 3: Polydactyly 3D



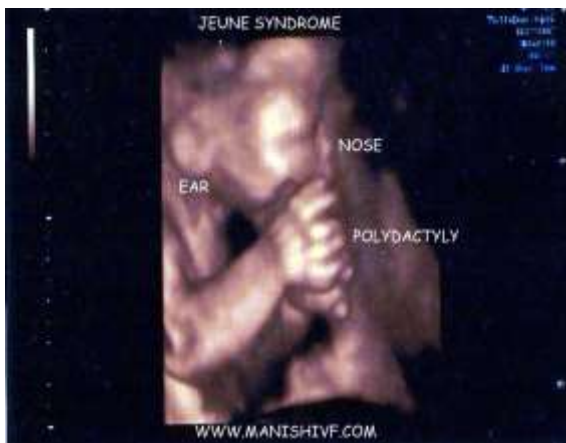

Fig. 3: Polydactyly 3D



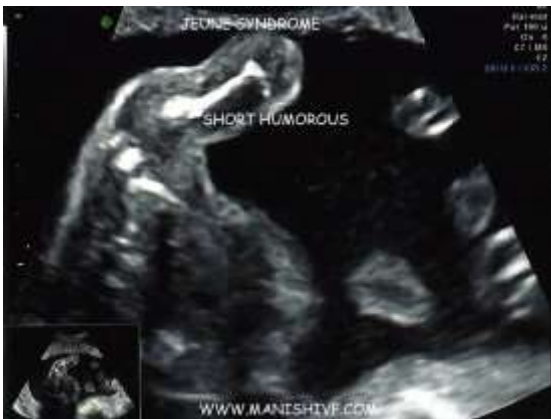

Fig. 4: Short Humerus



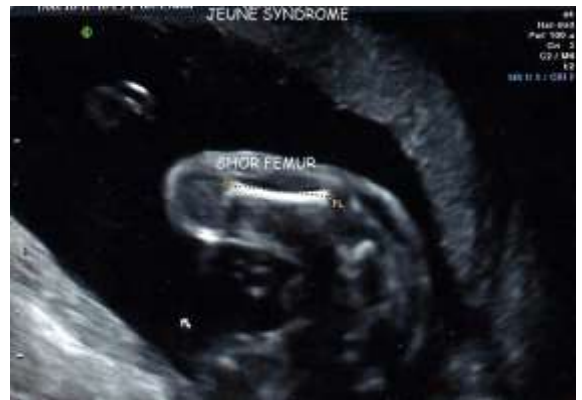

Fig. 5: Short Femur

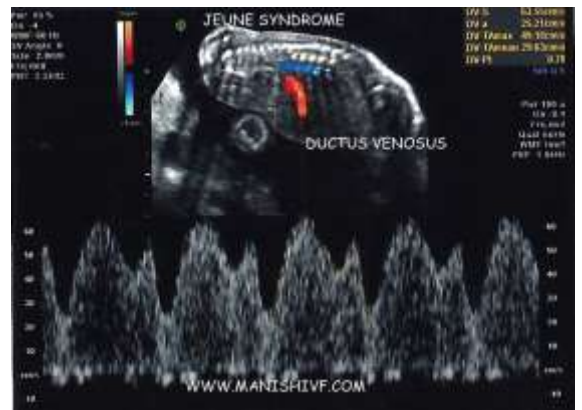

Fig. 6: Normal Ductus Venosus



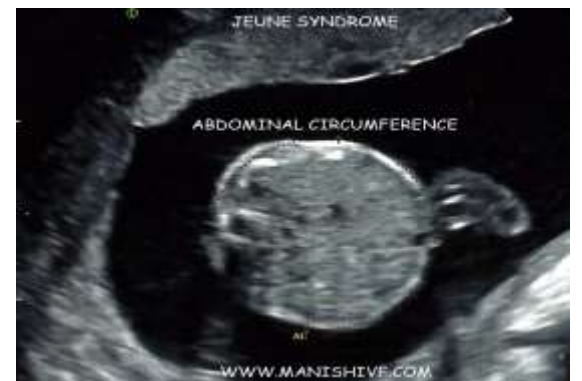

Fig. 7: Abdominal Circumference



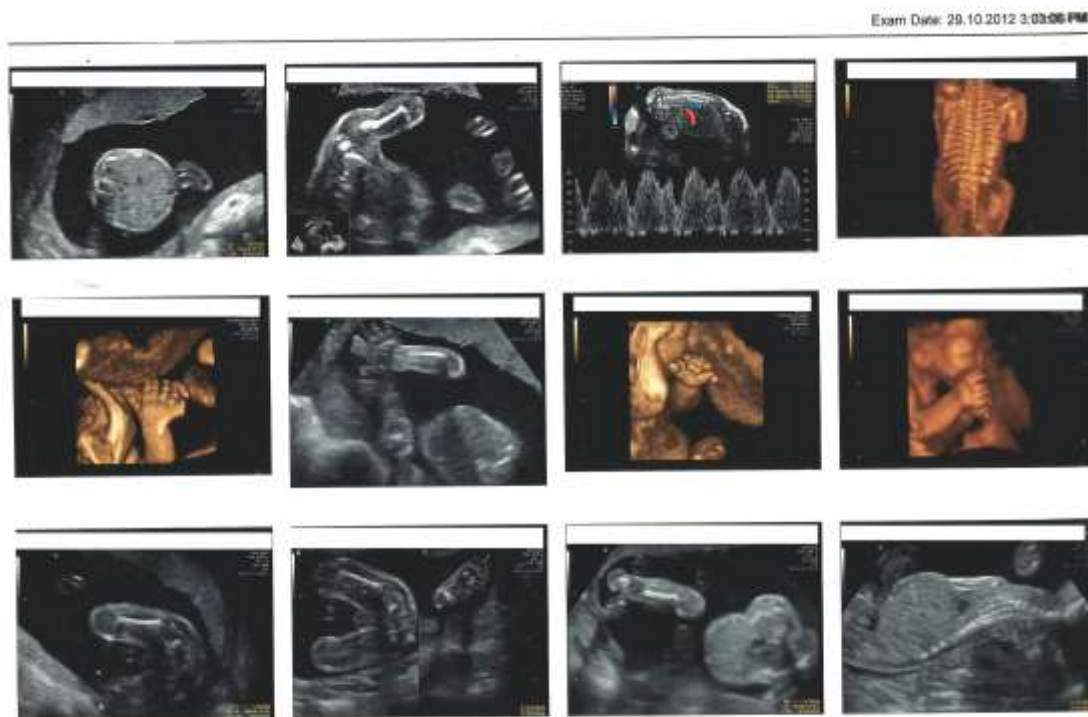

Page 1 of 1

A case of Jeune syndrome

Follow up

- She had terminated previous pregnancy somewhere else so autopsy findings were not found.
- She again came with pregnancy after 4 years.
- Her LMP IS 9/11/2015.
- Present ultrasound revealed no obvious fetal anomalies.
- Fetal biometry suggestive of NORMAL fetal growth as per gestation.
- Fetal Maturity is about 14week 3 Days at the time of scan.
- Normal and adequate quantity of liquor.
- Primary evaluation of fetal heart by 4 chamber heart, 3 vv and STIC shows no abnormality on present examination.
- There is no polydactyly.
- Her EDD is 15/8/2016. And she delivered normal male child of 2.9 kg on 04/08/2016

Normal usg in this pregnancy and normal healthy baby.....

ID: D22766-16-02-18-1

Exam Date: 18.02.2016 09:39:20



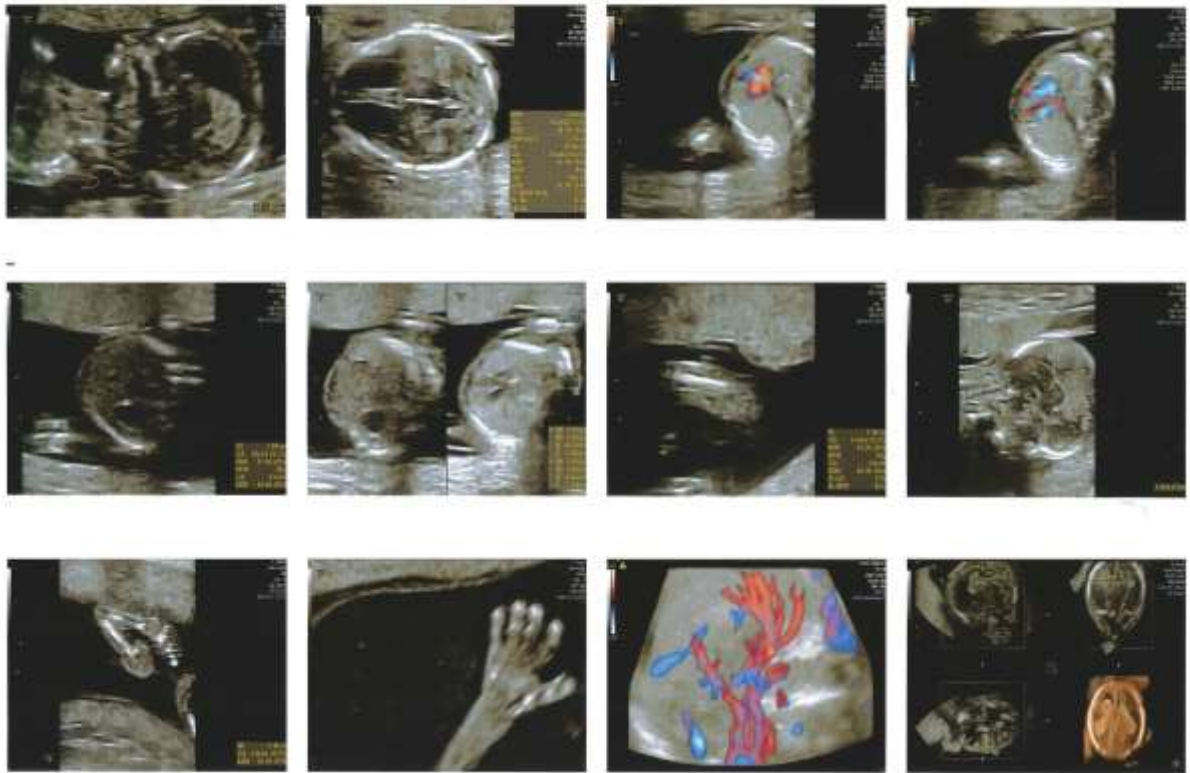

Page 1 of 1



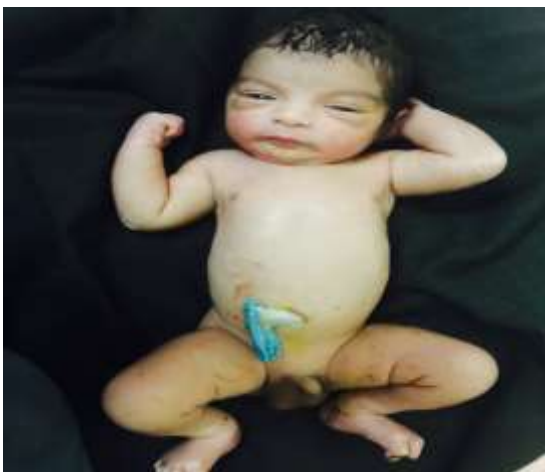

References

1. Diana W. Bianchi; Timothy M. Crombleholme; Mary E. D'Alton (2000). *Fetology: diagnosis & management of the fetal patient*. McGraw-Hill Professional. pp. 673. ISBN 978-0-8385-2570-8. Retrieved 25 November 2010.
2. Schinzel, A., Savoldelli, G., Briner, J., Schubiger, G. Prenatal sonographic diagnosis of Jeune syndrome. *Radiology* 154:777-778,1986.
3. Phillips, S. J., Magsamen, B. F., Punnett, H. H., Kistenmacher, M. L., Campo, R. D. Fine structure of skeletal dysplasia as seen in pseudoachondroplastic spondyloepiphyseal dysplasia and asphyxiating thoracic dystrophy. In: Bergsma, D.: *Skeletal Dysplasias*. Amsterdam: Excerpta Medica (pub.) 1974. Pp. 314-326.
4. Wilson, D. J., Weleber, R. G., Beals, R. K. Retinal dystrophy in Jeune's syndrome. *Arch. Ophthalmol.* 105:651-657, 1987. [PubMed:3619740, related citations]
5. Shokeir, M. H. K., Houston, C. S., Awen, C. F. Asphyxiating thoracic chondrodystrophy: association with renal disease and evidence for possible heterozygous expression.
6. Shah, K. J. Renal lesion in Jeune's syndrome. *Brit. J. Radiol.* 53: 432-436, 1980. [PubMed: 7388274, related citations].
7. Asphyxiating thoracic dystrophy. *Genetics Home Reference*. 2008; <http://ghr.nlm.nih.gov/condition=asphyxiatingthoracicdystrophy>.
8. Harold Chen, MD, MS, FAAP, FACMG. Asphyxiating Thoracic Dystrophy (Jeune Syndrome). *Medscape Reference*. April 2015; <http://emedicine.medscape.com/article/945537-overview>.
9. Landing, B. H., Wells, T. R., Claireaux, A. E. Morphometric analysis of liver lesions in cystic

- diseases of childhood. *Hum. Path.* 11 (suppl.):549-560,1980. [PubMed: 7429505, related citations].
10. Herdman, R. C., Langer, L. O., Jr. The thoracic asphyxiating dystrophy and renal disease. *Am. J. Dis. Child.* 116:192-201,1968. [PubMed: 5665861, related citations].
 11. Morgan, N. V., Bacchelli, C., Gissen, P., Morton, J., Ferrero, G. B., Silengo, M., Labrune, P., Casteels, I., Hall, C., Cox, P., Kelly, D. A., Trembath, R. C., Scambler, P. J., Maher, E. R., Goodman, F. R., Johnson, C. A. A locus for asphyxiating thoracic dystrophy, ATD, maps to chromosome 15q13. *J. Med. Genet.* 40:431-435,2003. [PubMed: 12807964, related citations].
 12. Phillips, S. J., Magsamen, B. F., Punnett, H. H., Kistenmacher, M. L., Campo, R. D. Fine structure of skeletal dysplasia as seen in pseudoachondroplastic spondyloepiphyseal dysplasia and asphyxiating thoracic dystrophy. In: Bergsma, D.: *Skeletal Dysplasias*. Amsterdam: Excerpta Medica (pub.) 1974. Pp. 314-326.
 13. Huber, C., Cormier-Daire, V. Ciliary disorder of the skeleton. *Am. J. Med. Genet.* 160C:165-174,2012. [PubMed: 22791528]
 14. Barnes, N. D., Hull, D., Symons, J. S. Thoracic dystrophy. *Arch. Dis. Child.* 44:11-17,1969. [PubMed: 5765978, related citations]