

Role of uterine artery Doppler in early prediction of pre-eclampsia and intrauterine growth restriction at 16-24 weeks of gestation

V.S. Prasanna Kumar Reddy^{1,*}, V. Manasvi², Aradhana Giri³

¹Associate Professor, ²Post Graduate, ³Professor, ^{1,3}Dept. of Obstetrics & Gynecology, ²Dept. of Radio-diagnosis, MNR Medical College and Hospital, Sangareddy, Telangana, India

***Corresponding Author:**

Email: spkrvuchuru@yahoo.com

Received: 21st May, 2018

Accepted: 30th May, 2018

Abstract

Introduction: Pre-eclampsia and intrauterine growth restriction are important causes of maternal and perinatal morbidity and mortality. Gestational age at the onset of pre-eclampsia will determine the degree of fetal compromise. Hence, early detection of preeclampsia is important to improve maternal and perinatal outcome. Utero placental circulation can be non-invasively assessed by Doppler analysis of uterine arteries.

Aims and Objectives: The aim of our study is early prediction of pre-eclampsia and Intra uterine growth restriction by Doppler assessment of uterine artery.

Materials and Methods: 100 antenatal women of singleton pregnancy at 16-24 weeks of gestation were selected for study in the department of Obstetrics and Gynecology at MNR Medical College, Sangareddy from May 2015 to April 2016. Doppler evaluation of uterine artery along with routine biometry was done.

Results: Out of 100 cases studied, 19 patients showed abnormal uterine artery Doppler results and among these 16(84.2%) developed preeclampsia, 8(42%) had intrauterine growth restriction, 6(31.5%) babies required NICU admission and 2(10.5%) intrauterine fetal deaths were noted. Sensitivity and specificity to detect pre-eclampsia was 84.2% and 83% respectively and that of intrauterine growth restriction was 42% and 96% respectively.

Conclusion: Uterine artery notching, high PI, RI in uterine artery Doppler analysis can be a good screening tool for early prediction of pre-eclampsia and intrauterine growth restriction.

Keywords: Pre-eclampsia, Intrauterine growth restriction, Uterine artery Doppler.

Introduction

Pre-eclampsia affects 2-5% of pregnancies and is an important cause of perinatal and maternal morbidity and mortality.¹ Intrauterine growth restriction is often defined on the basis of weight below the 10th percentile for gestational age.²⁻⁴ Growth restriction in most cases is caused by placental insufficiency. In some cases, cause of growth restriction cannot be detected. Irrespective of etiology, growth restricted fetuses carry poor prognosis and associated increased risk of intrauterine fetal demise, neonatal morbidity and neonatal death. Therefore, early detection and proper surveillance are required to improve the outcome and this can be achieved by non-invasively studying the uteroplacental circulation by sampling the uterine arteries. In pre-eclampsia, there is pathological increase in placental vascular resistance and this can be detected by Doppler study of the maternal uterine arteries. Blood flow in uterine artery in non-gravid state is 50ml per minute and it increases to about 700ml/min in third trimester. Hence, by mid second trimester, uterine artery waveforms show high end diastolic velocity with continuous forward flow throughout diastole. Failure of normal trophoblastic invasion can lead to increased resistance and reduced perfusion of placenta.^{5,6} In non-pregnant state and in early pregnancy, uterine artery flow is of high pulsatility with a high systolic and low diastolic flow. Early diastolic notch may be present physiologically. This

usually disappears by 24 weeks of pregnancy. Presence of notching beyond this is an indicator of increased resistance in uterine artery. If end diastolic flow does not increase or if notching is evident at the start of diastole, this may be associated with pregnancy induced hypertension, pre-eclampsia, abruptio placenta, intrauterine growth restriction.⁷ In very high grades of dysfunction of placenta, diastolic flow may be absent or even reversed. Absent flow or reversal of flow are alarming and may precede fetal death or signal a very high risk of abnormal neurological outcome in the fetus. High resistive index (RI), persistent notching of uterine artery and high pulsatility index (PI) are the best screening tools. Uterine artery notching may be unilateral or bilateral. Simultaneous presence of intra-systolic notch represents an extremely high impedance. PI value of 1.45 is used as a reference to differentiate between normal and abnormal values. PI >1.45 with bilateral notching indicates severe ischemia. RI value of 0.33-0.55 may be considered normal.

Materials and Methods

An observational study was done over a period of 1 year in 100 antenatal women attending Obstetrics and Gynecology department in MNR Medical College and Hospital, Sangareddy during the period of May 2015 to April 2016. 100 pregnant women between 16-24 weeks of gestational age with singleton pregnancy were

included in the study. Women with multiple gestation and congenital anomaly of the fetus were excluded from the study. Uterine artery assessment was done transabdominally. Each uterine artery was sampled soon after the crossing of the iliac vessels. Colour Doppler gives a map of blood flow superimposed on the normal 2D image and is used to identify a particular blood vessel and sample the blood velocity within that vessel. Spectral Doppler gives a graph of blood velocity versus time- the Doppler waveform. This waveform is analysed to detect changes in resistance to the blood flow. Pulsatility Index, Resistive Index values and presence or absence of diastolic notching were noted. These patients were followed up till delivery and maternal and neonatal outcome was noted.

Results

The present study consisted of 100 antenatal cases with singleton pregnancy between 16-24 weeks gestation. Out of these 100, 60% of women were primi gravida. Abnormal Doppler study consisted of presence of uterine artery notching, increased PI > 1.45 and increased RI. In our study, out of 100, abnormal Doppler results were noted in 19%. Among those with abnormal Doppler results, pre-eclampsia was seen in 84.2%. 8(42%) fetuses had IUGR and were small for gestational

age, 6 (31.5%) required NICU admission. Intrauterine death occurred in 2(10.5%) cases. Sensitivity and specificity to detect pre-eclampsia was 84.2% and 83% and that of IUGR was 42% and 96% respectively. Positive predictive value for pre-eclampsia and IUGR was 55% and 72.7% respectively. Negative predictive value for pre-eclampsia and IUGR was 95% and 87.6% respectively.

Table 1: Parity distribution

Gravida	Number of women	Percentage
G1	60	60%
G2	36	36%
G3 and more	4	4%
Total	100	100%

Table 2: Abnormal uterine artery Doppler

Abnormal uterine artery Doppler	Frequency	Percentage
Present	19	19%
Absent	81	81%
Total	100	100%

Table 3: Pre-eclampsia and perinatal outcomes in women with abnormal uterine artery Doppler (n=19)

Outcome	Number of women	Percentage
Pre-eclampsia	16	84.2%
IUGR	8	42%
NICU admission	6	31.5%
Intrauterine fetal death	2	10.5%

Table 4: Role of uterine artery Doppler in predicting pre-eclampsia and intrauterine growth restriction

Outcome	Sensitivity	Specificity	PPV	NPV
Preeclampsia	84.2%	83%	55%	95%
IUGR	42%	96%	72.7%	87.6%

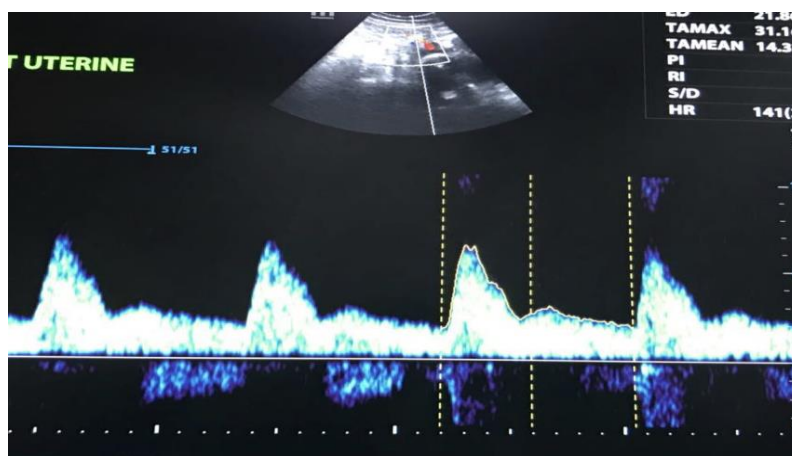

Fig. 1: Showing notching in the uterine artery

Discussion

Doppler velocimetry uses high frequency sound for investigation of blood flow. The physiology of the fetomaternal unit can be determined by Doppler flow study. This provides vital information to the obstetrician for subsequent approach in pregnancy. Hence, Doppler studies of uterine arteries are needed for timely interventions to be taken by early prediction of pre-eclampsia and intrauterine growth restriction to prevent complications.

Preeclampsia and intrauterine growth restriction are major causes of maternal and neonatal complications.^{8,9} Abnormal Uterine artery Doppler at 16-24 weeks is associated with adverse pregnancy outcomes such as preeclampsia and IUGR. Hence Doppler analysis can be useful for identifying high risk pregnancies and in providing good antenatal surveillance and improving perinatal outcomes. Non-invasive study of uteroplacental circulation can be done by Doppler analysis of uterine arteries.¹⁰ In our study, Doppler analysis consisted of looking for presence or absence of diastolic notch, PI and RI values. Out of 100 women, 16% developed pre-eclampsia and this is close to the study by Gupta Shashi et al¹¹ and higher compared to a study by Irion et al (4%).¹² A study by Zimmermann et al,¹³ impedance to uterine arterial flow was measured at 21-24 weeks of gestational age. The prevalence of pre-eclampsia in their study was 18% which is almost the same as in our study.

Our study has predicted pre-eclampsia and intrauterine growth restriction with good specificity and sensitivity. A study by Becker R et al¹⁴ also demonstrated that Doppler study of the uterine arteries at 20-23 weeks has good diagnostic value. In pre-eclamptic women, 8 babies were associated with intrauterine growth restriction, intrauterine death was noted in 2 cases. 31.5% babies born to pre-eclamptic women required NICU admission.

In our study, the role of uterine artery Doppler in predicting pre-eclampsia has sensitivity and specificity of 84.25 and 83% respectively and IUGR had sensitivity and specificity of 42% and 96% respectively. In a study by Valenisise et al,¹⁵ sensitivity and specificity to detect pre-eclampsia were 89% and 93% and for IUGR was 67% and 95% respectively, which is close to our study.

It is seen that uterine artery notching and increased pulsatility index (PI) is good predictor of pre-eclampsia and increased resistive index (RI) for intrauterine growth restriction. This is in agreement with study by Cnossen et al.¹⁶

Conclusion

Utero-placental circulation can be assessed noninvasively by Doppler study of uterine arteries as abnormal Doppler study is associated with outcomes such as pre-eclampsia, intrauterine growth restriction and perinatal mortality. Increased pulsatility index (PI), persistence of uterine artery notch and increased resistive

index (RI) can be a good predictor of pre-eclampsia and intrauterine growth restriction. Hence, Doppler analysis of uterine arteries should be included along with routine biometry in second trimester ultrasound for early prediction of pre-eclampsia and to avoid subsequent perinatal morbidity and mortality.

References

1. Espinoza J, Romero R, Nien JK, Gomez R, Kusanvoic JP, Goncalves LF, Medina L, Edwin S, Hassan S, Carstens M, Gonzalez R. Identification of patients at risk for early onset and/or severe pre-eclampsia with the use of uterine artery Doppler velocimetry and placental growth factor. *Am J Obstet Gynecol.* 2007;326:e1-13.
2. Galbraith RS, Karchmar EJ, Piercy WN, Low JA. The clinical prediction of intrauterine growth retardation. *Am J Obstet Gynecol.* 1979;133:281-286.
3. Reed K, Droegmueller W. Intrauterine growth retardation. In: Centrullo CL, Sbarra AJ, editors. The problem-oriented medical record. New York: Plenum; 1984. P. 174-194.
4. Divon MY, Chamberlain PF, Sipos L, et al. Identification of the small for gestational age fetus with the use of gestational age-independent indices of fetal growth. *Am J Obstet Gynecol.* 1986;155:1197-1201.
5. Khong TY, De Wolf F, Robertson WB, Brosens I. Inadequate maternal vascular response to placentation in pregnancies complicated by preeclampsia and by small for gestational age infants. *Br J Obstet Gynecol.* 1986;93:1049-1059.
6. Lin S, Shimizu I, Suehara N, et al. Uterine artery Doppler velocimetry in relation to trophoblast migration into myometrium of the placental bed. *Obstet Gynecol.* 1995;85:760-765.
7. Valcamonico A, Danti L, Frusca T, et al. Absent end-diastolic velocity in umbilical artery: risk of neonatal morbidity and brain damage. *Am J Obstet Gynecol.* 1994;170:796-801.
8. Khan KS, Wojdyla D, Say L, et al. WHO analysis of causes of maternal death: a systematic review. *Lancet* 2006; 367: 1066-74.
9. Sibai B, Dekker G, Kupferminc M. Pre-eclampsia. *Lancet.* 2005;365:785-99.
10. Campbell S, Pearce JMF, Hackett G, et al. Qualitative assessment of uteroplacental blood flow: Early screening test for high risk pregnancies. *Obstet Gynecol.* 1986;68:649-53.
11. Gupta Shashi, Gupta Pradeep Kumar, Bodani Preeti, Khamsara Anshu. Transvaginal Doppler of uteroplacental circulation in early prediction of preeclampsia by observing bilateral uterine artery notch and resistance index at 12-16 weeks of gestation. *J Obstet Gynecol India.* 2009;59(6):541-546.
12. Irion O, Masse J, Forest JC, Moutquin JM. Prediction of eclampsia, low birth weight for gestation and prematurity by uterine artery blood flow velocity waveform analysis in low risk nulliparous women. *Br J Obstet Gynaecol.* 1998;105:422-9.
13. Zimmerman P, Eirio V, Koskinen J, Kujansuu E, Ranta T. Doppler assessment of the uterine and uteroplacental circulation in the second trimester in pregnancies at high risk for preeclampsia and/or intrauterine growth retardation: comparison and correlation between different Doppler parameters. *Ultrasound Obstet Gynecol.* 1997;9:330-8.
14. Becker R, Vonk R, Vollert W, Entezami M. Doppler Sonography of uterine arteries at 20-23 weeks: Risk

- assessment of adverse pregnancy outcomes by quantification of impedance and notch. *J Perinat Med.* 2005;30:388-94.
15. Valensise H, Bezzeccheri V, Rizzo G, Tranquilli AL, Garzetti GG, Romanini C. Doppler velocimetry of uterine artery as a screening test for gestational hypertension. *Ultrasound Obstet Gynecol.* 1993;3:18-22.
 16. Cnossen JS, Morris RK, ter Riet G, et al. Use of uterine artery Doppler ultrasonography to predict preeclampsia and intrauterine growth restriction: a systematic review and bivariable meta-analysis. *CMAJ.* 2008;178:701-711.

How to cite this article: Reddy V.S.P.K, Manasvi V., Giri A. Role of uterine artery Doppler in early prediction of pre-eclampsia and intrauterine growth restriction at 16-24 weeks of gestation. *Ind J Obstet Gynecol Res.* 2018;5(3):395-398.